



Volume 2 Issue 2
2025

DOI: 10.5281/
zenodo.15191171

Corresponding Author

Dr. Uddalok Das
Doctors Quarter G-4, North
Bengal Medical College and
Hospital, Sushruta Nagar, Pin –
734012, Dist – Darjeeling,
West Bengal, India
E-mail: rikdas05@gmail.com

Available from: [https://
esrfjrjms.co.in/index.php/main/
article/view/59](https://esrfjrjms.co.in/index.php/main/article/view/59)

Published by: Eureka Sciencetech Research
Foundation, Kolkata.

Online access: <https://esrfjrjms.co.in>

Radiology Quiz

Uddalok Das

Senior Resident, Department of Radiodiagnosis, North Bengal Medical College and Hospital

QUESTION 1

A 25-year-old female presents to the antenatal USG clinic.



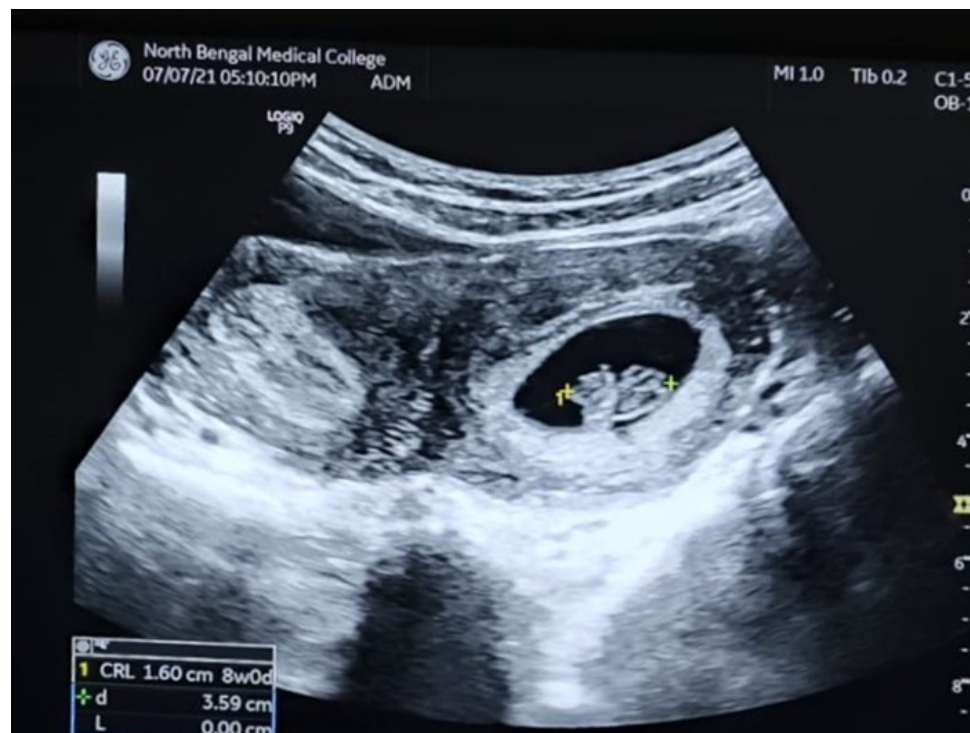

- Describe the findings
- What is your diagnosis?
- What is the investigation of choice in Mullerian anomalies?
- What is the treatment for septate uterus?

ANSWERS

- Transvaginal Ultrasonography shows two separate uterine cavities with intervening myometrial tissue and a left-sided cavity containing a gestational sac.
- A Bicornuate uterus with pregnancy in the left cornu.
- Magnetic Resonance Imaging.
- Septoplasty.

Articles in The ESRF Research Journal for Undergraduate Medical Students are Open Access articles published under a Creative Commons Attribution-Non Commercial 4.0 International License (CC BY-NC). This license permits use, distribution, and reproduction in any medium, provided the original work is properly cited, but it cannot be used for commercial purposes and it cannot be changed in any way.



QUESTION 2

A 20-year-old adult female on OCPs complains of headaches



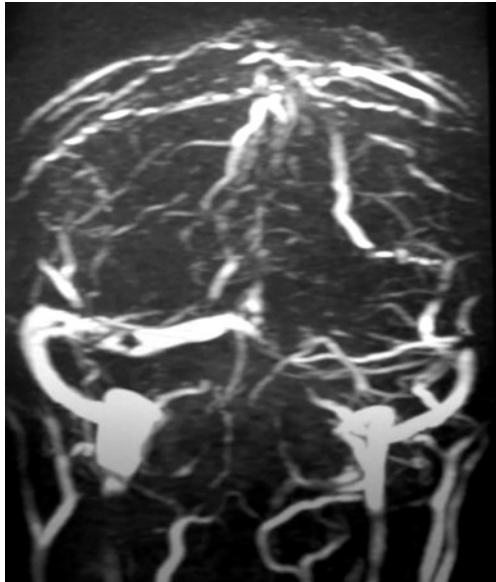

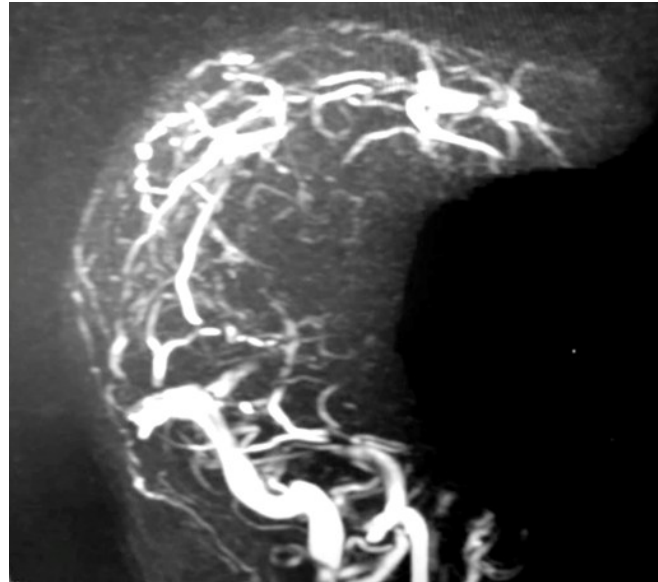

- What is the name of the modality?
- Does it use contrast media?
- What is the finding?
- Can MRI be done in claustrophobic patients?

a. Magnetic Resonance Venography of the Brain.

b. No.

c. Long segment thrombus in superior sagittal sinus causing non-visualization of the same in MR venogram.

d. Yes, such patients can be asked to get imaging from an open gantry MRI system.

ANSWERS



Articles in The ESRF Research Journal for Undergraduate Medical Students are Open Access articles published under a Creative Commons Attribution-Non Commercial 4.0 International License (CC BY-NC). This license permits use, distribution, and reproduction in any medium, provided the original work is properly cited, but it cannot be used for commercial purposes and it cannot be changed in any way.